

Capsular Weakness around Breast Implant: A Non-Recognized Complication

Pedro Salinero Arquero¹, Fabiana Cristina Zanata², Lydia Masako Ferreira², Fabio Xerfan Nahas^{2*}

1. Clinica Dr. Pedro Arquero, Madrid, Spain
2. Division of Plastic Surgery, Federal University of São Paulo, São Paulo, Brazil

ABSTRACT

Capsular contraction is a frequent complication following breast augmentation. On the other hand, capsular weakness, a not widely recognized complication, may occur around the implant. A weak capsule allows the migration of the prosthesis to the lateral region of the thoracic region or inferiorly, towards the abdomen, due to gravitational forces. The cause of capsular weakness remains unresolved. Implant malposition, with lateral or downward displacement, breast asymmetry, improper contour, with implants moving in the pocket that compromise the aesthetic outcome of breast augmentation and require surgical correction may be different symptoms from the same clinical problem. Capsular weakness is a short or mid-term complication of breast augmentation. Most techniques aim to correct the malposition by making sutures to increase the resistance to the displacement of the implant, rearrange the structures using the capsule as flaps to remodel the envelope of the new pocket, obtaining a more stable and reliable result. In this article, four cases of displacement of breast prosthesis with capsular weakness are described and the surgical treatment that included a capsulotomy and capsulorrhaphy is described.

KEYWORDS

Capsular weakness; Dynamic deformity; Capsulorrhaphy; Capsuloplasty; Breast augmentation

Please cite this paper as:

Arquero PS, Zanata FC, Ferreira LM, Nahas FX. Capsular Weakness around Breast Implant: A Non-Recognized Complication. World J Plast Surg 2015;4(2):168-174.

INTRODUCTION

Capsular contraction is a frequent complication following breast augmentation and it was well described by Baker including the clinical aspects of hardness, stiffness and thickness of the capsule.¹⁻³ As new technologies emerged in the 1990s, such as the development of textured implant shells and the use of cohesive silicone gel, there was a decreased incidence of this complication. In the year 2000, the Institute of Medicine (IOM) released its report on complications resulting from the placement of silicone gel breast prostheses. The committee's work resulted in a 440-page report covering all aspects of silicone breast implants

* Corresponding Authors:

Fabio Xerfan Nahas, MD,
Division of Plastic Surgery- Federal
University of São Paulo,
Rua Napoleão de Barros, 715, 4º andar-
Vila Clementino- São Paulo-SP
E-mail: fabionahas@uol.com.br
Received: Dec. 28, 2014
Accepted: March 1, 2015

publications prior to that year, finding a capsular contracture rate ranging from 8% to 41%.⁴ The Mentor and Allergan pre-market approval studies, with 1007 and 940 women respectively, described the capsular contracture rate for saline and silicone gel implants as 15% on a strict follow-up of 10 years.⁵⁻⁹

On the other hand, the Baker classification did not mention the other side of the problem, a not widely recognized complication, the capsular weakness. Implant malposition, lateral or downward displacement, breast asymmetry, improper contour were consequences of capsular weakness that compromise the aesthetic outcome of breast augmentation and usually require surgical correction.^{2,10,11} The weak capsule allows the migration of the prosthesis to the lateral region of the thoracic region or inferiorly towards the abdomen due to gravitational forces. In such cases, the prostheses will partially occupy an abdominal position, the areola will be facing upwards and the patient would present an increased distance between the nipple and the infra-mammary fold, making the appearance of bottoming down or double bubble.¹²

As an intra-operative finding, macroscopically the surgeon can observe, in cases of capsular weakness, that the capsule is thin and lax. In some cases, it is possible to reach the glandular tissue through the capsule by blunt dissection. No matter numerous theories, the cause of capsular weakness remains unresolved. However, it is important to recognize and treat this condition.

CASE REPORT

CASE 1

A 25-year-old white female who presented breast hypotrophy was undergone breast augmentation with 400 ml round smooth, moderate profile silicone implants inserted through an inferior periareolar incision. Implants were placed in a retropectoral pocket. After 6 months, she presented for consultation complaining about bottoming down of both implants. A revision surgery of both breasts was performed through an infra-mammary incision. A capsulectomy of the lower pole associated with a capsuloplasty and capsulorrhaphy in the area of the inferior pole was done, defining the new inframammary fold. Breast implants were not changed (Figure 1).

CASE 2

A 19 year-old white female who presented breast hypotrophy with left tuberous breast was undergone breast augmentation with a 325 ml, round smooth, high profile silicone implants, through an inferior periareolar incision. Implants were placed in a retropectoral pocket. One month after surgery, she complained about bottoming down of the left implant. A capsulectomy with removal of the area superiorly to the new inframammary fold was performed on the left breast and a capsulorrhaphy was made at the left breast to define the new inframammary fold (Figure 2).

CASE 3

This 31 year-old white female came for consultation after 4 surgeries performed somewhere else. She had a 450 ml, round textured implants ultra-high profile silicone implants, inserted, first through axillary incisions and after through infra-mammary incisions. Implants were placed on a retropectoral pocket. Four months after the surgery, she complained about bottoming down of the right implant. A capsulotomy and capsulorrhaphy were performed to define the new inframammary fold (Figure 3).

CASE 4

A 25 year-old white female who presented breast hypotrophy was undergone breast augmentation with a 400 ml round smooth, ultra high profile silicone implants inserted through infra-mammary incisions. Implants were placed in a retropectoral pocket. After 6 months, she presented for consultation complaining about bottoming down of the left implant and capsular contraction in the right implant. A revision surgery of both breasts was performed with capsulotomy on the right breast and capsulotomy with capsulorrhaphy on the left, both in the area of the inferior pole, along the new infra-mammary fold. Breast implants were not changed (Figure 4).

DISCUSSION

Revision in breast augmentation surgery is a persistent and recurrent challenge to plastic surgeons. It is a complex procedure in secondary surgeries, with unpredictable results, especially in demanding patients.^{10,11,13} Although capsular contracture is a very well described complication with an objective classification, capsular weakness can have different clinical aspects and

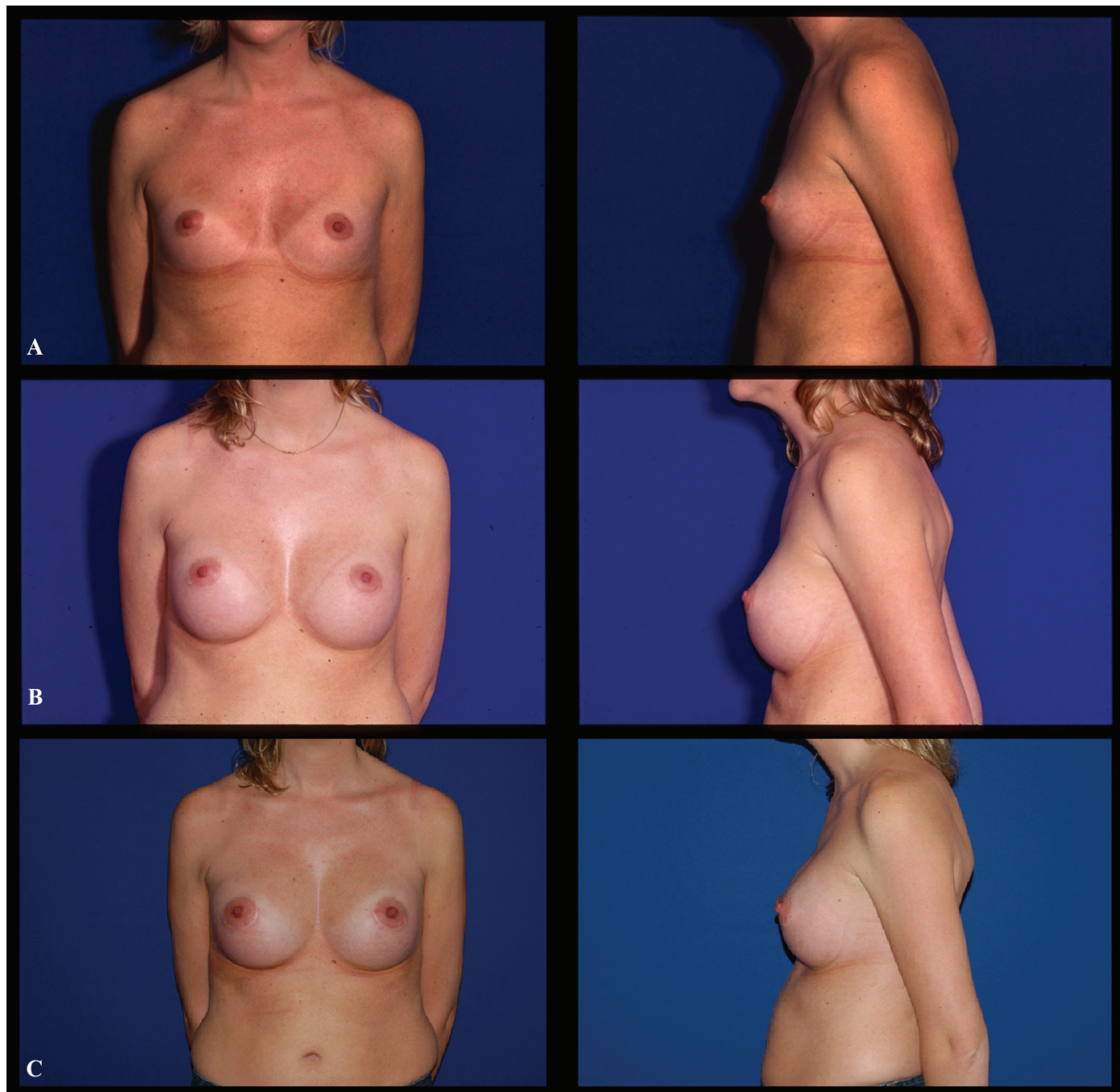

Fig. 1: Case 1 (Frontal and profile view): **A.** Preoperative aspect of a 25 year-old female who presented hypotrophic breasts. **B.** Six-month postoperative views after the first breast augmentation with a 400 ml round smooth silicone filled implants, moderate profile, presenting capsular weakness and lowering of both infra-mammary folds. **C.** Sixteen-month postoperative views after a capsulotomy and capsulorrhaphy with reinsertion of the implants.

surgical approaches.³

The senior surgeon often noted that capsular weakness is more frequently observed when smooth implants were used regardless its location (subglandular or retropectoral). The capsule is well formed, with a sinovial aspect, with or without some liquid in the pocket. It is not different from a normal and flexible breast, classified as Baker I.³ Furthermore, this condition is probably due to the mobile condition of these implants as opposed to the Velcro effect that occurs when textured or poliurethane implants were used. Prosthesis mobility tended to expand

the pocket in lax capsules.

Histological studies evaluated the amount of collagen type I and III and very large differences were found between different capsules.¹⁴⁻¹⁷ Type I collagen is a more structural and strong collagen whereas type III is a more flexible fiber.¹⁸ This must be interpreted as differences among the stiffness or compliance of the capsule.¹⁹ Therefore, not all capsules are the same. Further studies in clinical cases must be done to evaluate the differences between capsular contracture and capsular weakness.

The prosthesis displacement may occur due

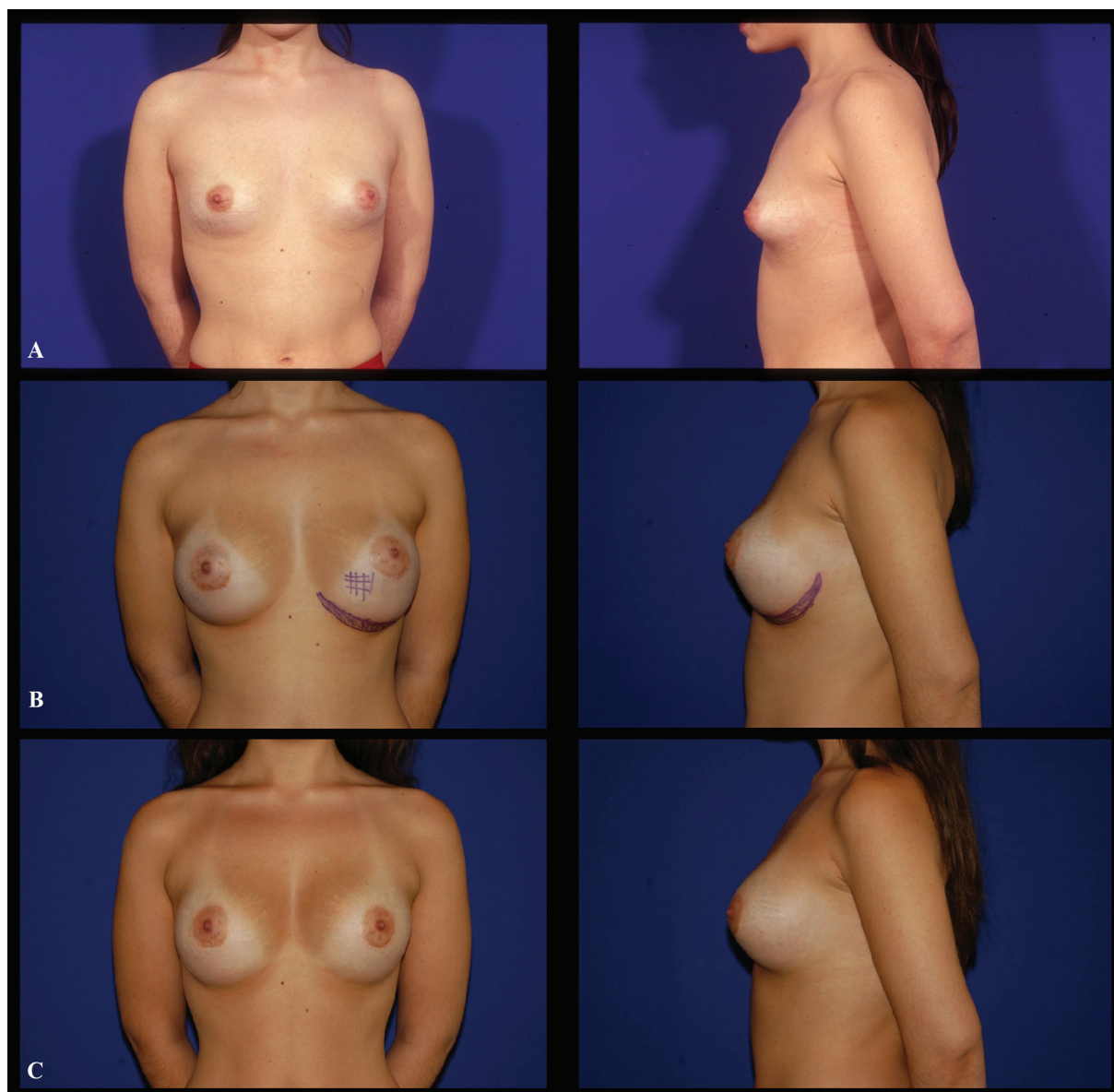

Fig. 2: Case 2 (Frontal and profile view): **A.** Preoperative aspect of a 19 year-old white female who presented a left tuberous breast. **B.** Seven-month postoperative aspect after the insertion of a 325 ml round smooth silicone filled implants, showing an evident displacement of the left prosthesis to the abdominal region. **C.** Nine-month postoperative aspect after a capsuloplasty of the left breast.

to gravity or muscle activity associated with a lax capsule. It can be applied a basic law of the mechanics of materials in the breast. As the breast, is a viscoelastic material, when the breast is loaded with an implant, it produces a stress that causes the breast to deform obtaining the augmentation. This behavior might be graphed in a theoretical material's stress-strain curve. This deformation will increase with time although the implant remains constant. This is a concept termed "creep deformation" on material science.¹⁹

If the capsular contraction does not happen, this stress continues to deform the pocket

enlarging the collagen fiber to the point of the elastic limit or yield point. The cells multiplication and the production of new fibers enlarge the existent tissue, making a permanent deformity, thus increasing the size and extension of the pocket. The weakened tissue allows the implant to move and increases the pouch.^{14,15,17}

The patients reported in this paper correspond to the type 2 by Massiha's classification of the Double Bubble deformity,¹² explained as high-compliance, low-stiffness/low-resilience breasts, with empty hypoplastic breast after pregnancy or nursing (most of the augmentation-

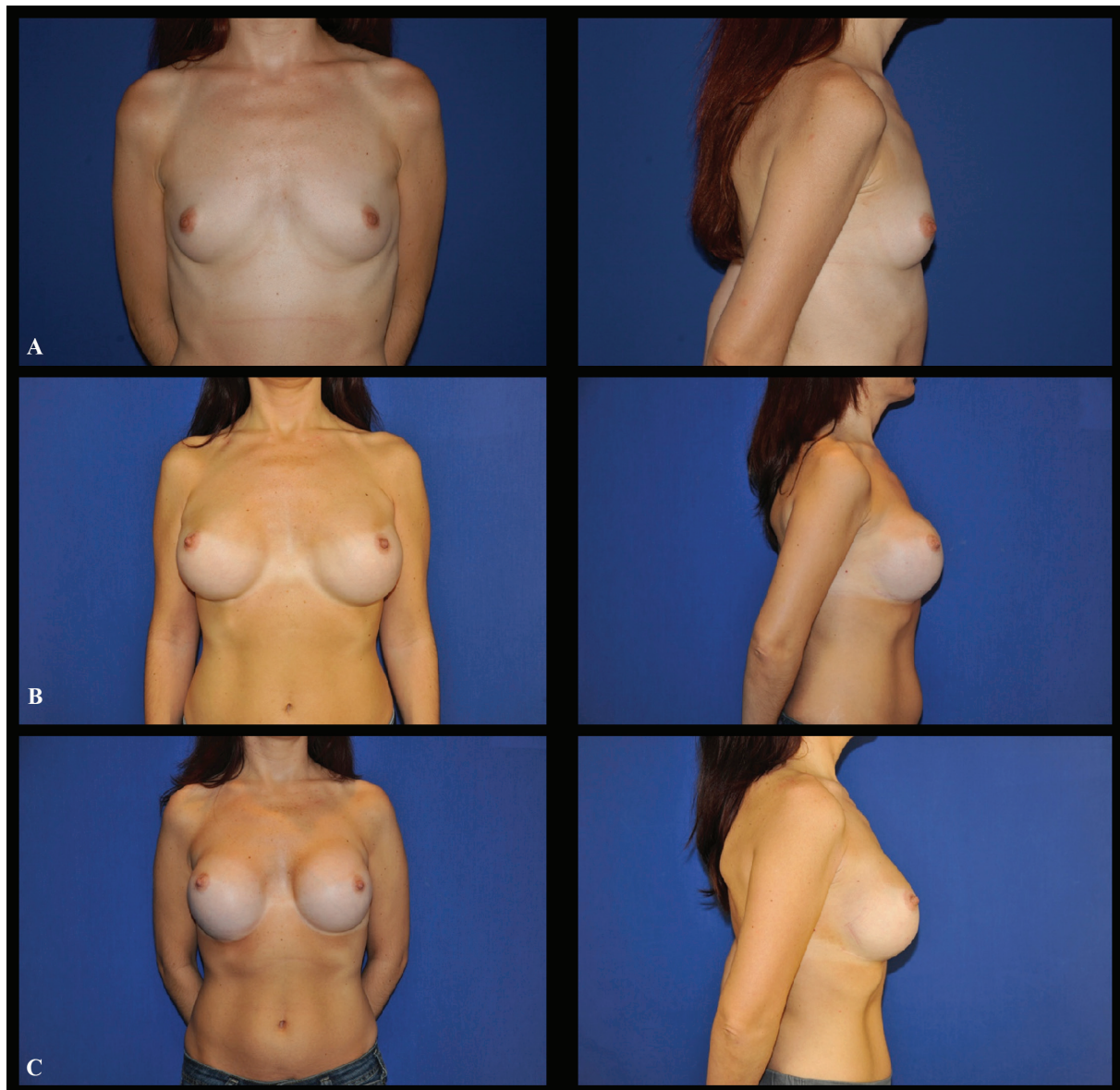

Fig. 3: Case 3 (Frontal and profile view): **A.** Preoperative aspect of a 31 year-old white female who presented hypotrophic breasts. **B.** Four months after the surgery with displacement of the implants. **C.** Twelve months postoperative aspect after revision of both breasts with capsulotomy and capsulorrhaphy to redefine the inframammary folds. Note the new position of both inframammary folds.

mastopexy procedures could be in this category). With lack of tissue support, this type of breast can cope with a large and high profile implants. Because of its low resilience, it might suffer a considerable amount of creep deformation on a long-term follow up.^{19,20}

It is impossible to predict which patients will develop capsular contracture. Similarly, it is not possible to evaluate which patients will present capsular weakness. The correction of both complications needs a second operation. The correction of this type of deformity can be achieved by using sutures attaching the

subcutaneous tissue and capsule to the pectoralis fascia, thus recreating the sub mammary sulcus. In cases of lateral positioning of the prosthesis, sutures can limit the lateral aspect of the pocket.^{11,20-23}

The use of the capsule on secondary cases should be considered. Although in these cases there is a capsular weakness, a mature capsule is more likely to have a stable fibrosis and could hold the implant in place. Capsular weakness, a short or midterm complication of breast augmentation, should be identified. To use sutures to limit the displacement of the

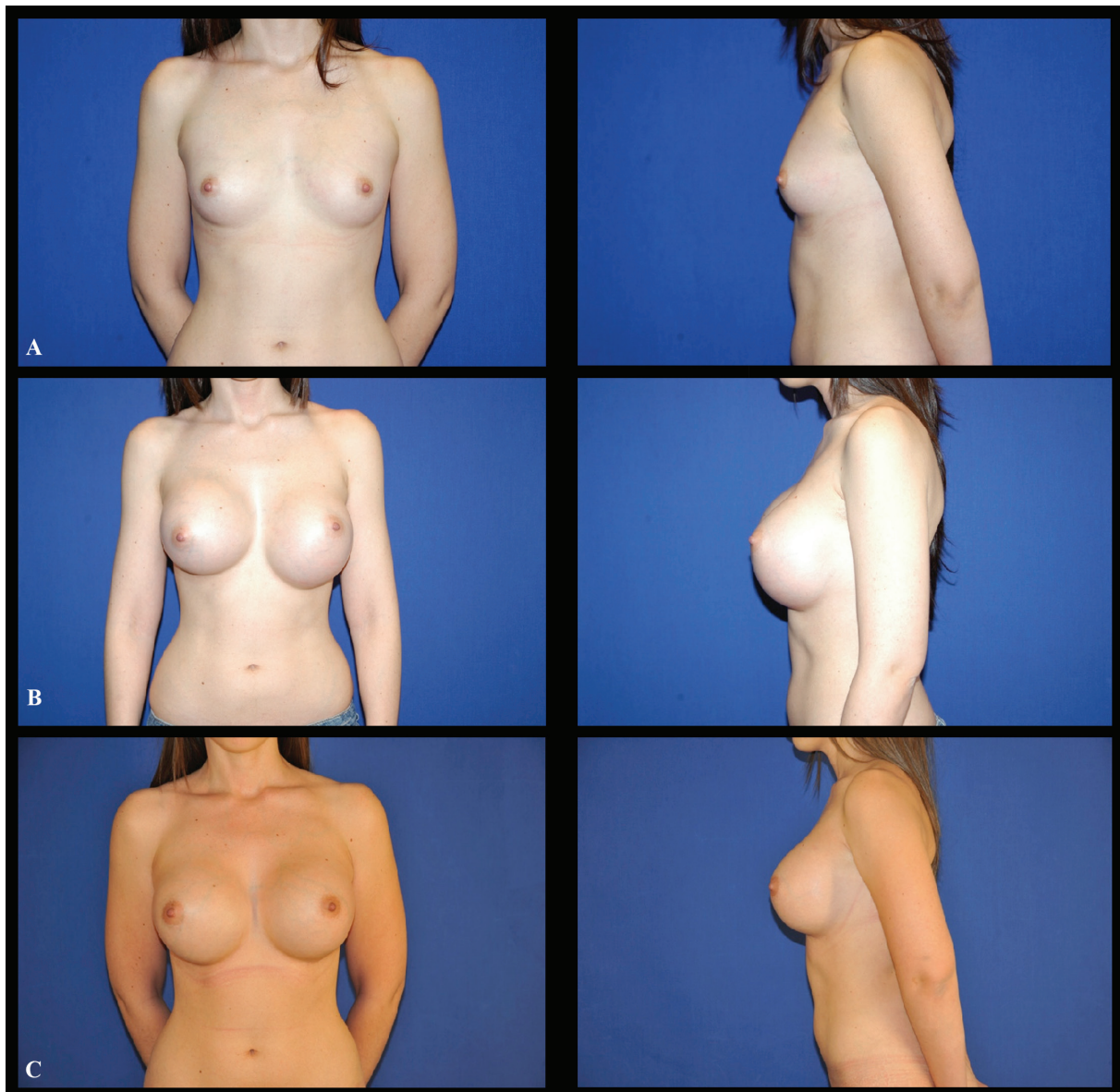

Fig. 4: Case 4 (Frontal and profile view): **A.** Preoperative aspect of a 25 year-old white female who presented breast hypotrophy. **B.** Six months postoperative aspect after a 400 ml round smooth silicone filled implants, showing an evident displacement of the left prosthesis to the abdominal region. **C.** Eighteen months postoperative aspect after a capsulotomy at the right breast and capsuloplasty at the left breast.

implant and to reduce pocket size by using the mature capsule as flaps to correct prosthesis malposition are efficient techniques to deal with this complication.

CONFLICT OF INTEREST

The authors declare no conflict of interest.

REFERENCES

- 1 Barbosa MVJ, Nahas FX, Ferreira LM. Capsulectomy: A mandatory procedure in the presence of capsular calcification. *Plast Reconstr Surg* 2006;**117**:1654-5.
- 2 Grewal NS, Fisher J. Why Do Patients Seek Revisionary Breast Surgery? *Aesthetic Surgery Journal* 2013;**33**:237-44.
- 3 Spear SL, Baker JL. Classification of capsular contracture after prosthetic breast reconstruction. *Plast Reconstr Surg* 1995;**96**:1119-23.
- 4 Grigg M, Bondurant S, Ernster VL, Herdman R, editors: Information for Women about the Safety of Silicone Breast Implants. The National Academies Press; 2000.

- 5 Cunningham BMDMS. The Mentor Core Study on Silicone Memory Gel Breast Implants: Outcomes and Safety. *Plast Reconstr Surg* 2007;**120**:19S-29S.
- 6 Maxwell GP, Van Natta BW, Murphy DK, Slicton A, Bengtson BP. Natrelle style 410 form-stable silicone breast implants: core study results at 6 years. *Aesthetic Surg J* 2012;**32**:709-17.
- 7 Stevens WG1, Pacella SJ, Gear AJ, Freeman ME, McWhorter C, Tenenbaum MJ, Stoker DA. Clinical experience with a fourth-generation textured silicone gel breast implant: a review of 1012 Mentor MemoryGel breast implants. *Aesthetic Plast Surg* 2008;**28**:642-7.
- 8 Blount AL, Martin MD, Lineberry KD, Kettaneh N, Alfonso DR. Capsular contracture rate in a low-risk population after primary augmentation mammoplasty. *Aesthetic Surg J* 2013;**33**:516-21.
- 9 Imran D, Javaid M, Lewis D, Attar KH. Capsular flap for correction of contour deformities of the breast. *Ann Plast Surg* 2005;**54**:662-3.
- 10 Khan UD. Muscle-splitting breast augmentation: A new pocket in a different plane. *Aesthetic Plast Surg* 2007;**31**:553-8.
- 11 Massiha H. Augmentation in ptotic and densely glandular breasts: Prevention, treatment, and classification of double-bubble deformity. *Ann Plast Surg* 2000;**44**:143-6.
- 12 Shestak KC, Davidson EH. Commentary on: An Innovative Procedure for the Treatment of Primary and Recurrent Capsular Contracture (CC) Following Breast Augmentation. *Aesthetic Surg J* 2013;**33**:1018-20.
- 13 Minami E, Koh IHJ, Ferreira JCR, Waitzberg AFL, Chifferi V, Rosewick TF, et al. The Composition and Behavior of Capsules around Smooth and Textured Breast Implants in Pigs. *Plast Reconstr Surg* 2006;**118**:874-84.
- 14 Gayou RM. Histological comparison of contracted and non-contracted capsules around silicone breast implants. *Plast Reconstr Surg* 1979;**63**:700-7.
- 15 McCoy BJ, Person P, Cohen IK. Collagen production and types in fibrous capsules around breast implants. *Plast Reconstr Surg* 1984;**73**:924-7.
- 16 Calvi ENC, Nahas FX, Barbosa MVJ, Ihara SSM, Calil JA, Ferreira LM. Immunohistochemical analysis of collagen content and types in the rectus abdominis muscle of cadavers of different ages. *Acta Cir Bras* 2011;**26**:3-7.
- 17 Calvi EN, Nahas FX, Barbosa MV, Calil JA, Ihara SS, Juliano Y, Ferreira LM. Collagen fibers in the rectus abdominis muscle of cadavers of different age. *Hernia* 2014;**18**:527-33.
- 18 Vegas MR, Martin del Yerro JL. Stiffness, compliance, resilience, and creep deformation: understanding implant-soft tissue dynamics in the augmented breast: fundamentals based on materials science. *Aesthetic Plast Surg* 2013;**37**:922-30.
- 19 de Chardon VM, Balaguer T, Chignon-Sicard B, Lebreton E. double breast contour in primary aesthetic breast augmentation incidence, prevention and treatment. *Ann Plast Surg* 2010;**64**:390-6.
- 20 Maxwell GP, Birchenough SA, Gabriel A. Efficacy of Neopectoral Pocket in Revisionary Breast Surgery. *Aesthetic Surg J* 2009;**29**:379-85.
- 21 Khan UD. High Transverse Capsuloplasty for the Correction of Malpositioned Implants Following Augmentation Mammoplasty in Partial Submuscular Plane. *Aesthetic Plast Surg* 2012;**36**:590-9.
- 22 Spear SL, Schwartz J, Dayan JH, Clemens MW. Outcome Assessment of Breast Distortion Following Submuscular Breast Augmentation. *Aesthetic Plast Surg* 2009;**33**:44-8.
- 23 Lee HK, Jin US, Lee YH. Subpectoral and Precapsular Implant Repositioning Technique: Correction of Capsular Contracture and Implant Malposition. *Aesthetic Plast Surg* 2011;**35**:1126-32.