

Medication-Related Osteonecrosis of the Jaw (MRONJ) due to Simvastatin: An Unusual Case Report

Sahand Samieirad ¹, Ali Labafchi ², Khashyar Famili ³, Haleh Hashemzadeh ^{4*}

1. Oral and maxillofacial Diseases Research Center, Mashhad University of Medical Sciences, Mashhad, Iran
2. Student Research Committee, Faculty of Dentistry, Mashhad University of Medical Sciences, Mashhad, Iran
3. Department of Oral and Maxillofacial Surgery, Dental School, Mashhad University of Medical Science, Mashhad, Iran
4. Department of Orthodontics, Tehran University of Medical Science, Tehran, Iran

ABSTRACT

Medication-related osteonecrosis of the jaw (MRONJ) is a serious pathological condition that usually results from anti-resorptive or anti-angiogenic drugs. We aimed to report an unusual MRONJ in a female patient due to long-term simvastatin administration. A 48-year female was referred to the Department of Oral and Maxillofacial, Mashhad Dental School, Mashhad, Iran in Dec 2019. She complained of pain, swelling, and infection in the right mandibular area with a history of extraction. Based on medical history, the patient received 40 mg of simvastatin daily for ten years to control hypercholesterolemia. According to clinical and radiographic examinations, as well as previous medical and dental records, the lesion diagnosis was detected as MRONJ. Moreover, histopathological examination of the lesion confirmed our clinical diagnosis. The necrotic bone was removed with caution. The PRF was then inserted, and the flap was sutured without any tension. No complications were observed on following-up, and all symptoms were discontinued. There was a correlation between the administration of high-dose simvastatin and MRONJ. Moreover, more clinical investigation with larger sample sizes is suggested.

KEYWORDS

Bisphosphonate-related; Osteonecrosis of the jaw; Simvastatin

Please cite this paper as:

Samieirad S, Labafchi A, Famili Kh, Hashemzadeh H. Medication-Related Osteonecrosis of the Jaw (MRONJ) due to Simvastatin: An Unusual Case Report. *World J Plast Surg* 2021;9(10):132-135. doi: 10.29252/wjps.10.1.132

INTRODUCTION

Although, medication-related osteonecrosis of the jaw (MRONJ) is a rare condition, the known adverse effect of anti-resorptive or anti-angiogenic drugs. ^{1,2} MRONJ manifests itself as the necrotic exposed bone lesions, generally in the mandible, and remain for at least eight weeks. ²⁻⁴ This condition may occur following tooth extraction or other types of oral surgeries. Osteonecrosis of the jaw (ONJ) has also been associated with new medications. ¹⁻⁵

Regarding the literature, there is no effective therapy for the treatment of ONJ at the moment. Hence, to avoid new cases of MRONJ, it is important for all oral and maxillofacial surgeons to be completely up-to-date with the etiopathological aspects of this lesion and to be aware of those drugs considered a danger. ¹⁻⁵

We aimed to report an unusual MRONJ case due to long-term simvastatin administration in the posterior mandible of a female patient.

*Corresponding Author:

Haleh Hashemzadeh, Postgraduate student, Department of Orthodontics, Tehran University of Medical Science, Tehran, Iran

Tel/Fax: +989129374240

Email: h_hashemzadeh@razi.tums.ac.ir

Received: November 16, 2020

Revised: December 2, 2020

CASE REPORT

A 48-year-old non-smoker female was referred to the Department of Oral and Maxillofacial, Mashhad Dental School, Mashhad, Iran, in Dec 2019.

The patient complained of swelling, pain and purulent drainage in posterior right mandible two months ago (Figure 1A). The panoramic radiograph (OPG) showed the segment of the necrotic bone within the ill-defined radiolucency (Figure 1B). The patient complained of painful right mandibular molars traumatically extracted about three months earlier (teeth 46 and 47).

The patient had no history of radiotherapy to the maxillofacial region as well as steroid therapy and malnutrition. Moreover, the bacterial culture test results of the region were negative. Therefore, we ruled out the probability of osteomyelitis, osteoradionecrosis, and steroid-induced necrosis. According

to the past medical history, the patient was treated with 40 mg of simvastatin daily for 10 years to control hypercholesterolemia. She did not receive any bisphosphonate drugs.

The possible diagnosis was MRONJ due to simvastatin drug, given the clinical and radiographic examinations as well as previous medical and dental records.

After obtaining the informed consent from the patient, the surgeon decided to perform the debridement and sequestrectomy of the necrotic mandibular lesion under local anesthesia. Moreover, PRF (platelet-rich fibrin) and the buccal flap were used for mandibular lesion coverage (Figure 2). Histopathological examination of the lesion confirmed our clinical diagnosis. The healing of the lesion was uneventful, with no complication.

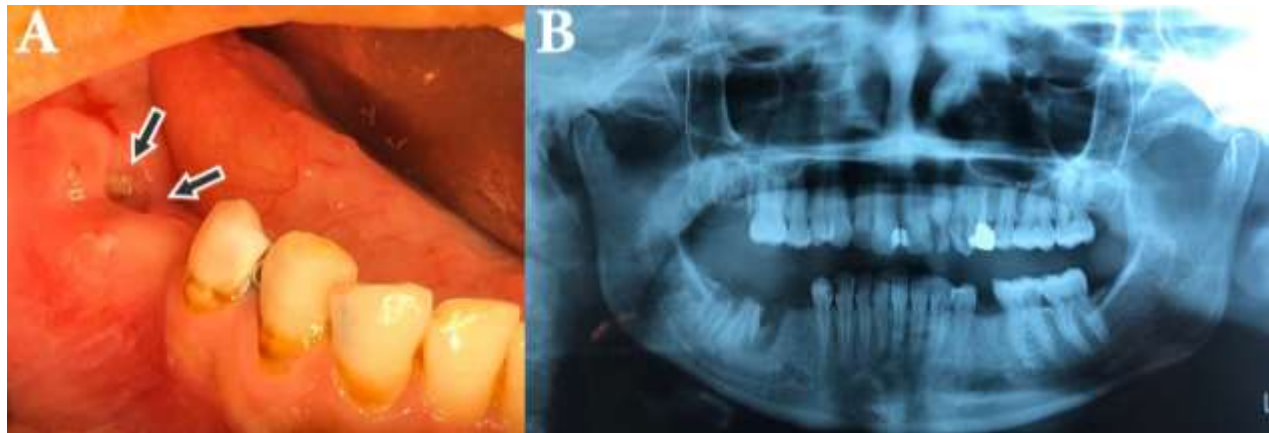

Fig. 1: Clinical (a) and radiographic (b) view of MRONJ.

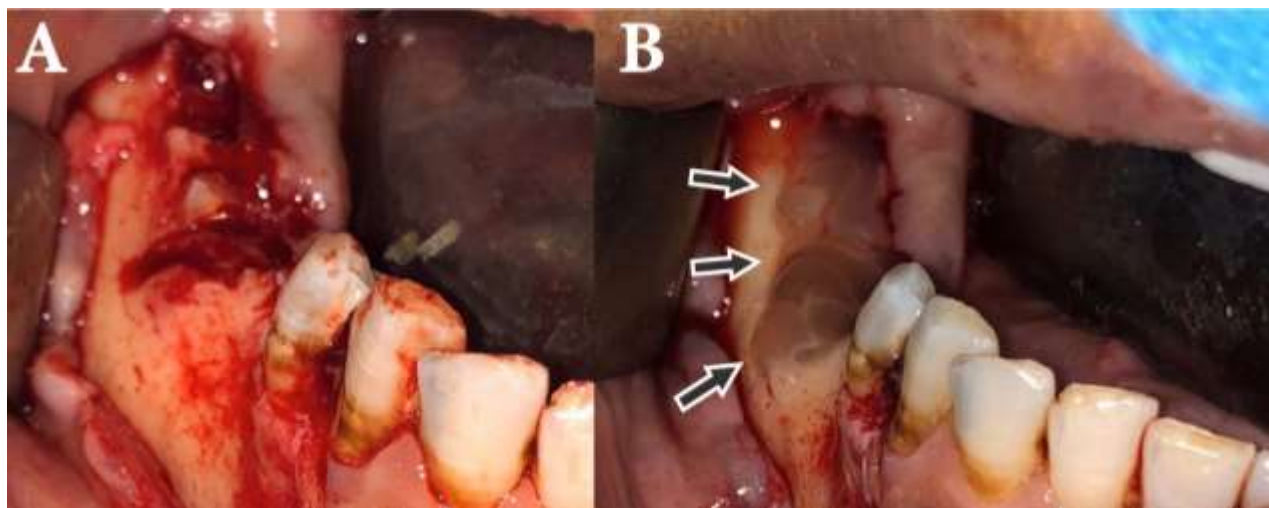

Fig. 2: A: Full-thickness flap elevation showed necrotic segment, B: PRF was adapted to the exposed bone region.

ETHICAL APPROVAL

All procedures performed in this study involving the human participant were following the ethical standards of our institutional Ethics Committee, Mashhad University of Medical Sciences, Mashhad, Iran (IR.MUMS.REC.1399.385) and in accordance with the 1964 Helsinki declaration. Informed consent was taken from the patient.

DISCUSSION

Bisphosphonates (BPs) and other antiresorptive medicines block the function of osteoclast and increase apoptosis, which contributing to reduced bone resorption and remodeling.^{6, 7} Based on the recent evidence, taking the high dose or long-term use of oral and IV forms of BP may result in adverse effects such as bisphosphonate-related osteonecrosis of the jaw (BRONJ).^{2, 4, 8}

This condition is also associated with other medications including antiresorptive agents, denosumab and some antiangiogenics such as sunitinib and bevacizumab.^{2, 4} Hence, in the literature, the term BRONJ was eventually replaced by MRONJ.¹⁻⁵

Simvastatin is a cholesterol-lowering drug with some therapeutic effects on bone angiogenesis.⁹ It appears to play a significant role in bone regeneration by directly participating in osteoblast activation as well as osteoclast inhibition.⁹ Statins drugs inhibit the mevalonate pathway by inhibiting HMG-CoA reductase.¹⁰ In other words, both BPs and simvastatin can block the mevalonate pathway and have a similar effect on osteoclasts, even though they impact different enzymes.^{5, 9, 10}

Long-term use of simvastatin might cause osteonecrosis of the jaw, similar to the present case. Two cases of maxillary MRONJ were reported in healthy and non-smoker patients who undertook high-doses of simvastatin for 20 years.⁴

CONCLUSION

There was a correlation between simvastatin and MRONJ. More clinical investigation with larger sample sizes is suggested.

ACKNOWLEDGEMENTS

The authors appreciate the continued support of the Research Council of Mashhad University of Medical Sciences, Mashhad, Iran, and the help of Dr. Maryam Daneshmand.

FUNDING

None.

CONFLICT OF INTERESTS

The authors declare that there is no conflict of interests.

REFERENCES

- 1 AlDhalaan NA, BaQais A, Al-Omar A. Medication-related Osteonecrosis of the Jaw: A Review. *Cureus* 2020;**12**(2):e6944. doi:10.7759/cureus.6944.
- 2 Eguia A, Bagan-Debon L, Cardona F. Review and update on drugs related to the development of osteonecrosis of the jaw. *Med Oral Patol Oral Cir Bucal* 2020;**25**(1):e71-e83. doi:10.4317/medoral.23191.
- 3 Fortunato L, Bennardo F, Buffone C, Giudice A. Is the application of platelet concentrates effective in the prevention and treatment of medication-related osteonecrosis of the jaw? A systematic review. *J Craniomaxillofac Surg* 2020;**48**(3):268-85. doi:10.1016/j.jcms.2020.01.014.
- 4 Giladi HZ, Gabay E, Machtei EE. Medication-Related Osteonecrosis of the Jaw in Patients Taking High-Dose Simvastatin. *J Oral Maxillofac Surg* 2020. doi:10.1016/j.joms.2020.01.009.
- 5 Sakamoto K, Osaki M, Hozumi A, Goto H, Fukushima T, Baba H, et al. Simvastatin suppresses dexamethasone-induced secretion of plasminogen activator inhibitor-1 in human bone marrow adipocytes. *BMC Musculoskelet Disord* 2011;**12**(1):82. doi:10.1186/1471-2474-12-82.
- 6 Rosella D, Papi P, Giardino R, Cicalini E, Piccoli L, Pompa G. Medication-related osteonecrosis of the jaw: Clinical and practical guidelines. *J Int Soc Prev Community Dent* 2016;**6**(2):97-104. doi:10.4103/2231-0762.178742.
- 7 Ruggiero SL, Dodson TB, Fantasia J, Goodday R, Aghaloo T, Mehrotra B, et al. American Association of Oral and Maxillofacial Surgeons

position paper on medication-related osteonecrosis of the jaw--2014 update. *J Oral Maxillofac Surg* 2014;**72**(10):1938-56.

doi:10.1016/j.joms.2014.04.031.

- 8 Samieirad S, Tohidi E. Accessory Mental Foramen in a Patient with Mandibular Bisphosphonate-Related Osteonecrosis of the Jaw (BRONJ) Lesion: A Case Report. *World J Plast Surg* 2020;**9**(1):92-8. doi:10.29252/wjps.9.1.92.
- 9 Gupta S, Del Fabbro M, Chang J. The impact of simvastatin intervention on the healing of bone, soft tissue, and TMJ cartilage in dentistry: a systematic review and meta-analysis. *Int J Implant Dent* 2019;**5**(1):17. doi:10.1186/s40729-019-0168-4.
- 10 Montero J, Manzano G, Albaladejo A. The role of topical simvastatin on bone regeneration: A systematic review. *J Clin Exp Dent* 2014;**6**(3):e286-90. doi:10.4317/jced.51415.