

Comparative Study of Modifying Meatal Advancement Glandular with Release Chord versus Snodgrass Surgical Methods Regarding the Repair of Distal Hypospadias

Shahnam Askarpour¹, Mehran Peyvasteh¹, Armin Mohamadi^{1*}, Mahmoud Khoshkhabar¹

1. Department of Surgery, Ahvaz Jundishapur University of Medical Sciences, Ahvaz, Iran

ABSTRACT

BACKGROUND

Hypospadias is one of the most common congenital anomalies of the external genitalia of boys. No single technique can be recommended for the repair of hypospadias in its various forms. We aimed to compare modify meatal advancement glandular with release chord versus Snodgrass surgical methods in the repair of distal hypospadias.

METHODS

In this study, conducted from Apr 2018 to the end of Sep 2020, all boys who underwent one of the two methods of Snodgrass and modify meatal advancement glanduplasty with release chord in Imam Khomeini and Abuzar Hospitals of Ahvaz, Southern Iran, were enrolled.

RESULTS

Forty-five patients underwent Snodgrass (group S) and 55 patients underwent modified meatal advancement glandular with release chord (group M). The mean age of patients and duration of surgical wound healing in the two groups did not differ significantly. There was no significant difference between the two groups in terms of complications, including Bleeding, Hematoma, Meatus stricture, Wound infection, detachment of the wound edge, chord after surgery, Balanitis and Urethral stricture but the incidence of fistula in patients undergoing Snodgrass repair was significantly higher than the group modify meatal advancement glandular with release chord ($P < 0.05$).

CONCLUSION

The method of modify meatal advancement glandular with release chord compared to Snodgrass method is associated with fewer complications due to surgery, although further studies are recommended.

KEYWORDS

Hypospadias; Snodgrass; Modify meatal advancement glanduplasty.

*Corresponding Author:

Dr Armin Mohamadi

Department of Surgery, Ahvaz Jundishapur University of Medical Sciences, Ahvaz, Iran.

Email: armin_my_4804@yahoo.com

Received: 14 May 2021

Revised: 10 Sep 2021

accepted: 26 Sep 2021

Please cite this paper as:

Askarpour Sh., Peyvasteh M., Mohamadi A., Khoshkhabar M. Comparative Study of Modifying Meatal Advancement Glandular with Release Chord versus Snodgrass Surgical Methods Regarding the Repair of Distal Hypospadias. World J Plast Surg. 2021;10(2):73-77.
doi: 10.29252/wjps.10.3.73

INTRODUCTION

Hypospadias is one of the most common congenital anomalies of the external genitalia of boys, occurring in approximately one in every 250 infants or approximately one in every 125 live boys^{1,2}. Numerous classification systems have been introduced for hypospadias, all of which divide hypospadias into anterior (distal), medial, and posterior (proximal) types according to the location of the urinary meatus. Anterior hypospadias (distal) accounts for 50% of cases and includes glandular, coronal and subcoronal. The median type is 30% of patients and includes the distal penile, body, and proximal penile, and the posterior type is 20% of cases including penoscrotal, scrotal and perineal^{3,4}. Several surgical techniques for hypospadias repair have been developed that depend on the site of the urethral meatus in children¹. However, no single method can be recommended to correct hypospadias, and surgeons traditionally divide hypospadias into distal and proximal defects. Based on reports, the outcomes of anterior hypospadias repair are desirable, with a low incidence of redo surgery, however complications were seen in up to 10% of subjects. Generally, postoperative complications often occur within 7-10 d following surgery in most cases. However, long-term follow-up is required due to delayed presentation of the urethral fistula and recurrent curvature of the penis after puberty^{5,6}.

The TIP (Tubularized Incised Plate) or Snodgrass technique was introduced in 1994 in terms of the simple Thiersch-Duplay technique, which involved urethral tubing. A critical step in the Snodgrass technique is cutting through the midline of the urethral plate, which widens a narrow plate into a square in the depths of the urethra, resulting in a new slit meatus and a new normal diameter urethra⁷. Although this technique is easy to perform and has good aesthetic and functional results, several complications have been reported, the most common of which is meatal/neorethral stenosis, for which several causes have been suggested. During repair, technical problems include making a meatus with a very narrow duct or rigid glanuplasty, ischemia or xerotica narrowing balanitis, and the most important cause of scarring following posterior urethral incision are some of the causes of this complication⁵.

The technique of meatal advancement glanuplasty (MAGPI) was first described in 1981 by Duckett⁸. In 2002, the MAGPI method was modified, which became known as modify meatal advancement glandular technique with release chordi. Using the principles of maximal urethral lifting with a length of 2.5-2 cm, by releasing the urethra, it reached the level of the bulbar and used the BEAM method for urethroplasty⁹.

In fact, the distal hypospadias repair techniques should be simple and result in functional benefits and satisfactory outcomes. Despite the development of multiple repair methods, there is no acceptable approach for complications¹⁰. In different studies, comparisons have been made between the hypospadias repair technique, but considering that no study has compared these techniques so far, we decided to compare the two techniques in distal hypospadias repair by designing and implementing this study.

MATERIAL AND METHODS

In this study, conducted from Apr 2018 to the end of Sep 2020, all boys who underwent one of the two methods of Snodgrass and modify meatal advancement glanuplasty with release chordi in Imam Khomeini and Abuzar hospitals of Ahvaz, southern Iran, were enrolled. The sampling method was census, and all patients who underwent distal hypospadias repair during our study were examined. Information including patient profile, age, time of operation, type of technique, postoperative bleeding, hematoma, meatus stricture, Fistula, wound infection, Detachment of the wound edge, chordi after surgery, balanitis and urethral stricture contained in their file were extracted. Obviously, those patients whose examination results in the file are incomplete or distorted were excluded from the study.

The study was approved by the Ethics Committee of Ahvaz Jundishapur University of Medical Sciences (IR.AJUMS.HGOLESTAN.REC.1399.061). The written informed consent was obtained from all parents of patients, their parents, or legal guardian.

Statistical Analysis

Data were analyzed using SPSS software (ver. 24, Chicago, IL, USA). To determine the normal or abnormal distribution of quantitative data, the

Kolmogorov–Smirnov test was used. Independent *t* test was used to compare the mean of data with normal distribution and Mann-Whitney test was used for data with abnormal distribution. On the other hand, Chi-square test and Fisher’s exact test were used to compare qualitative data. *P*-value less than 0.05 was considered significant.

RESULTS

One hundred patients were enrolled. Forty-five

patients underwent Snodgrass (group S) and 55 patients underwent modified meatal advancement glandular with release chordi (group M) (Figure 1 and 2). The mean age of patients in the two groups was compared with each other, there was no significant difference (Table 1). The frequency of each postoperative complication in groups (M) and (S) was compared with each other (Table 2). According to Table 2, the only complication that differed significantly between the two groups was

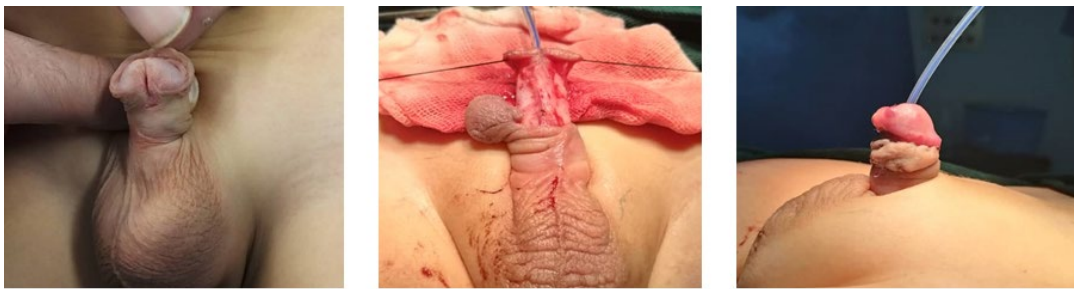

Fig. 1: Snodgrass technique for hypospadias repairing



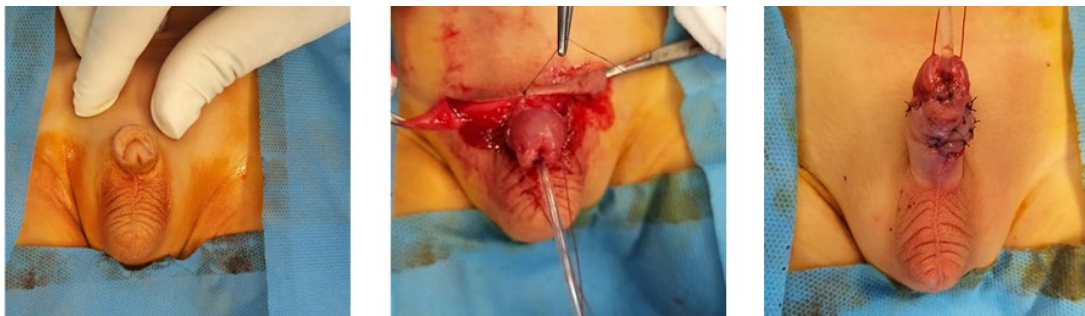

Fig. 2: Modify meatal advancement glandular with release chordi for hypospadias repairin

Table 1: Comparison of mean age of patients in the two groups

Age (yr) Mean (SD)		Test	P-value
Group (S)	Group (M)		
6.08 (2.54)	5.86 (2.22)	Independent- <i>t</i>	0.649

Table 2: Comparison of the frequency of postoperative complications in groups (M) and (S) with each other

Complications	Group (S)	Group (M)	Test	P-value
Bleeding	1 (2.2)	2 (3.6)	Fisher's exact	1.000
Hematoma	2 (4.4)	3 (5.5)	Fisher's exact	1.000
Meatus stricture	2 (4.4)	1 (1.8)	Fisher's exact	0.587
Fistula	10 (22.2)	4 (7.3)	Fisher's exact	0.043
Wound infection	2 (4.4)	1 (1.8)	Fisher's exact	0.587
Detachment of the wound edge	2 (4.4)	1 (1.8)	Fisher's exact	0.587
chordi after surgery	3 (6.7)	1 (1.8)	Fisher's exact	0.324
Balanitis	1 (2.2)	2 (3.6)	Fisher's exact	1.000
Urethral stricture	3 (6.7)	0 (0)	Fisher's exact	0.088

Table 3: Comparison of mean duration of surgical wound healing of patients

Healing duration (d)		Test	P-value
Group (S)	Group (M)		
14.17 (3.29)	13.98 (2.79)	Independent- <i>t</i>	0.748

fistula, which had a significantly higher incidence of fistula in group S than group M. The mean duration of surgical wound healing of patients in the two groups was compared with each other, there was no significant difference (Table 3).

DISCUSSION

Hypospadias remains a challenging problem for surgeons. Various surgical techniques have been described for repairing anterior hypospadias MAGPI, Snodgrass, Mathieu, Arap, Mustard, and Barcat, among which MAGPI and Snodgrass are the most commonly used methods worldwide¹¹. The current concept in hypospadias surgery is based on complete one-step repair of the deformity and should lead to functional excellence and a normal penis⁵.

Although over 300 surgical techniques are available for hypospadias repair, treatment is still challenging because of related complications. Based on studies, potential long-term sequelae of hypospadias repair are reported in 30% of these surgical approaches globally¹². In the present study, 100 patients in the two groups were compared. The mean age of patients in the two groups did not differ significantly. The mean duration of surgical wound healing was not significantly different between the two groups. On the other hand, there was no significant difference between the two groups in terms of complications, including bleeding, hematoma, meatus stricture, wound infection, detachment of the wound edge, chordi after surgery, balanitis and urethral stricture. On the other hand, the incidence of fistula in patients undergoing Snodgrass repair was significantly higher than the group modify meatal advancement glandular with release chordi. In general, one of the common complication of hypospadias repair is fistula. The incidence of fistula formation following hypospadias repair has estimated 4%-25%¹³. In this regard, the most complication due to Snodgrass method, fistula was reported, which is in line with the results of the present study¹⁴. On the other hand, the incidence of fistula after repair by modifying

meatal glandular repair method was reported to be very small, which confirms the findings of the present study¹⁵.

According to our study, the method of modify meatal advancement glandular with release chordi compared to Snodgrass method is associated with fewer complications due to surgery. The successful outcome of hypospadias operation depends mainly on surgeons' experience, flap circulation, type of suture, type of instruments, and neourethral protecting cover^{11, 16}.

We achieved acceptable results for the both methods. However, the most important limitation in the following study is the limitation on sample size and retrospective sampling, so further studies in this field are recommended.

CONCLUSION

Modifying the meatal advancement glandular method showed a satisfactory outcome for hypospodias repairing compared to the Snodgrass method. The incidence of complications including Bleeding, Hematoma, Meatus stricture, Wound infection, Detachment of the wound edge, chordi after surgery, Balanitis and Urethral stricture are same between the two methods. Nonetheless, the incidence of fistula in the Snodgrass method is significantly higher than modify meatal advancement glandular method with release chordi. As a result, further studies and larger sample sizes to determine the premier technique in this area are recommended.

ACKNOWLEDGEMENTS

The authors are thankful of Clinical Research Development units, Imam Khomeini and Abuzar Hospitals for their assistance.

CONFLICT OF INTERESTS

The authors declare that they have no competing interests.

REFERENCES

1. van der Zanden LE, van Rooij IA, Feitz WF, Franke B, Knoers NV, Roeleveld N. Aetiology of hypospadias: a systematic review of genes and environment. *Hum Reprod Update* 2012 May-Jun;18(3):260-83.
2. Springer A, Van Den Heijkant M, Baumann S. Worldwide prevalence of hypospadias. *J Pediatr Urol* 2016;12(3):152.e1-. e7.
3. Baskin LS. Hypospadias and urethral development. *J Urol* 2000 Mar;163(3):951-6.
4. Rübber I, Stein R. [Hypospadias : Insights and challenges]. *Urologe A* 2017 Oct;56(10):1256-65.
5. Alngaar Y, Alshahat O, Zayid T. A comparative study between Snodgrass and urethral advancement methods in the repair of distal penile Hypospadias. *Al-Azhar International Medical Journal* 2020.
6. Bhat A, Mandal AK. Acute postoperative complications of hypospadias repair. *Indian J Urol* 2008;24(2):241.
7. Snodgrass W, Bush N. Primary hypospadias repair techniques: A review of the evidence. *Urol Ann* 2016 Oct-Dec;8(4):403-8.
8. Duckett JW, Snyder III HM. Meatal advancement and glanuloplasty hypospadias repair after 1,000 cases: avoidance of meatal stenosis and regression. *J Urol* 1992;147(3):665-9.
9. Taneli C, Genç A, Günsar C, et al. Modification of meatal advancement and glanuloplasty for correction of distal hypospadias. *Scand J Urol Nephrol* 2004;38(2):122-4.
10. Keays MA, Dave S. Current hypospadias management: Diagnosis, surgical management, and long-term patient-centred outcomes. *Canadian Urological Association Journal* 2017;11(1-2Suppl1):S48.
11. Hasoon MA. Comparative Study in Anterior Distal Hypospadias Reconstruction Utilizing Different Techniques (Mathieu and Snodgrass): Outcome, Complications and Failure Rate. *IOSR J Pharm* 2013;3:53-9.
12. Springer A, Krois W, Horcher E. Trends in hypospadias surgery: results of a worldwide survey. *Europ Urol* 2011;60(6):1184-9.
13. Holland A, Abubacker M, Smith G, Cass D. Management of urethrocutaneous fistula following hypospadias repair. *Pediatr Surg Int* 2008;24(9):1047.
14. Zhou Y, Lu J, Takahashi G. Snodgrass procedure for primary hypospadias repair. *Int J Urol* 2002;9(4):215-8.
15. Shukla AK, Singh AP, Sharma P, Shukla J. MAGPI technique for distal penile hypospadias; modifications to improve outcome at a single center. *Arch Int Surg* 2016;6(4):201.
16. Moradi M, Moradi Aa, Ghaderpanah F. Comparison of Snodgrass and Mathieu surgical techniques in anterior distal shaft hypospadias repair. *Urol J* 2005; 2(1):28-31.